# MYCOTIC ANEURYSM OF THE RIGHT ILIAC ARTERY: IMAGING DIAGNOSIS AND CORRELATION WITH PATHOLOGICAL FINDINGS

G.C. Colin<sup>1</sup>, J.-L. Dargent<sup>2</sup>, E. Agneessens<sup>1</sup>, V. Scavée<sup>3</sup>, J.-P. Haxhe<sup>3</sup>, P. Bosschaert<sup>1</sup>

We report the case of a 55-year-old woman who presented at the emergency department with hypogastric pain, fever, clinical signs of sepsis and a critical inflammation syndrome in her blood test values.

CT-scan of the abdomen demonstrated an infected aneurysm of the right iliac artery. The patient underwent surgery with a favorable outcome.

Histological examination of resected artery was performed and compared to the CT features. The authors review the literature and stress the importance of early diagnosis and treatement.

Key-word: Aneurysm, mycotic.

Infectious aneurysms are almost invariably of bacterial origin. It is a rare life-threatening disease, with a mortality reaching 67% in the absence of an early treatment (1), due to hemorrhage and uncontrolled sepsis.

Clinical and biological findings are not specific and the diagnostic is often delayed. In the presence of fever and sepsis, CT is the imaging method of choice as several features may indicate the infectious origin and distinguish from atherosclerotic aneurysms.

## Case report

A 55-year-old woman was admitted in our institution because of fever and abdominal pain.

Upon admission, she presented with tachycardia (110 bpm) and slightly decreased blood pressure (110/70 mmHg). Infection of the lower urinary tract was suspected at first. Blood tests showed an important inflammatory syndrome with increased C-reactive protein (CRP) levels (34 mg/dL, normal: < 1 mg/dL). However, urine analysis did not disclose any abnormal findings. A CT-scan of the whole abdomen was performed (Fig. 1).

CT revealed an important infiltration of the retroperitoneal fat surrounding the distal part of the abdominal aorta as well as the proximal portion of the right iliac artery. The density of the infiltrated fat was evaluated at 20 HU, which was hardly compatible with blood. The infiltration also involved the pelvic retroperitoneal space. After contrast

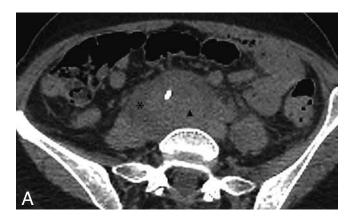

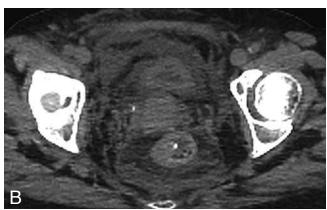

Fig. 1. — Abdominal CT examination without contrast injection. A. Axial view of the origin of iliac arteries shows massive infiltration of retroperitoneal fat by fluid (mean density: 20 UH) with loss of border on the right psoas muscle (\*). Before the vertebral body, density is slightly higher, at 40 HU (arrowhead). B. Axial view of the inferior pelvis: massive infiltration of the inferior retroperitoneal fat.

injection (Fig. 2), CT demonstrated a large aneurysm that was located in the proximal part of the right iliac artery and measured 44 x 31 mm in axial view. Based on these clinical and radiological findings, the diagnosis of infected aneurysm of the right iliac artery was rendered. The patient was surgically treated 3 days after admission. She is alive and doing well 2 years after the operation.

*From:* 1. Department of Radiology, Clinique St-Pierre Ottignies, Belgium, 2. Department of Pathology, IPG Gosselies, Belgium, 3. Department of Surgery, Clinique St-Pierre Ottignies, Belgium.

Address for correspondence: Dr G.C. Colin, M.D., Department of Radiology, Clinique St-Pierre Ottignies, B-1340 Ottignies, Belgium. E-mail: geoffreycolin1@hotmail.com

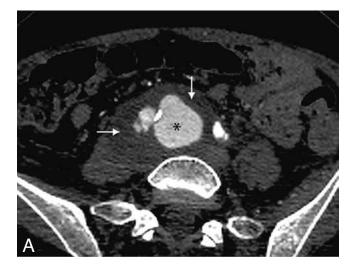

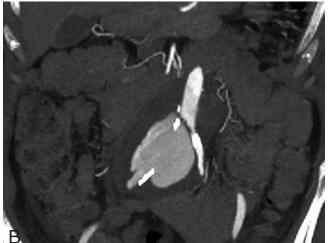

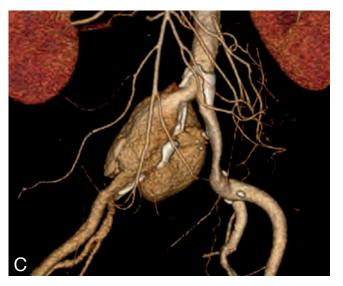

Fig. 2. — Abdominal CT examination after intravascular contrast injection (arterial phase), axial (A) and coronal MIP (B) views and VRT (C). Saccular shaped aneurysm (44 x 31 mm) of the right iliac artery (\*) surrounded by fat infiltration. A hypoattenuating ring is seen around the aneurysm (white arrows). Poor atheromatosis of arteries and absence of calcification and thrombus in the aneurysm are noted.

#### **Discussion**

Infected aneurysms are uncommon disorders. In fact, they represent less than 1% of all aortic aneurysms (2). First described by Sir William Osler in 1895, they were during a long time called "mycotic" aneurysms. They are almost always of bacterial origin. Staphylococcus aureus is the most frequent pathogen implicated in this particular disease (MSSA and MRSA), followed by Salmonella species and Streptococcus species. In contrast, Salmonella species are much more common in East Asian countries (2, 3). Notably, fungi are found exceptionally in mycotic aneurysms. The currently accepted term "infected aneurysm" is therefore more appropriate.

Historically, bacterial endocarditis has been the most predisposing condition. However, due to the widespread use of antibiotics, immunosuppression is the main risk factor and is present in 50 to 70% of cases (4): chronic renal failure, diabetes mellitus, corticotherapy or malignancy. Intravenous injection of drugs is another risk.

In most instances, infection produces the aneurysm. Rarely does an infected aneurysm result from the infection of a pre-existing aneurysm. Different mechanisms have been described to explain the entry of the bacteria in the vascular wall, including embolization within the vasa vasorum, direct infection of the intima (owing to a pre-existing intimal defect), infection by contiguity from a neighboring infectious process, and direct inoculation (iatrogenic or traumatic).

Patients are almost always symptomatic, but the diagnosis is often delayed because symptoms are not specific. Pain is the most frequent symptom; observed in 65 to 90% of cases (3-5). Other symptoms include fever of unknown origin (50%), chills, and sepsis. The classic triad of fever, pain and pulsating abdominal mass is very uncommon (3, 4). Blood test

often shows elevated CRP and leucocytosis. Blood cultures may be negative in up to 50% of patients. In our particular patient, PB cultures were positive for *Staphylococcus aureus* on two occasions.

In earlier angiographic studies, infected aneurysms did no have specific features that distinguish them from atherosclerotic aneurysms except for sudden appearance, rapid progression or uncommon location (6, 7). Indeed, the infra-renal aorta is a typical localization but combined involvement of other parts of the aorta (thoracic, thoraco-abdominal and supra-renal) account for the majority of cases. In opposition, 85% of atherosclerotic aneurysms are localized in the infra-renal aorta.

At present, multidetector CT angiography is the best imaging method for infected aneurysms, because of its availability and rapidity in emergency cases. In fact, several CT-scan features may indicate an infectious origin in aneurysms: at a very early stage, before aneurysmal formation, the arterial wall becomes irregular. A peri-arterial edema is often present, usually appearing as a hypoattenuating fat stranding or a concentric rim (2, 8). A mass may develop in the peri-arterial soft tissue, displaying homogeneous or heterogeneous enhancement after contrast injection. Such peri-arterial changes persist after the develop-

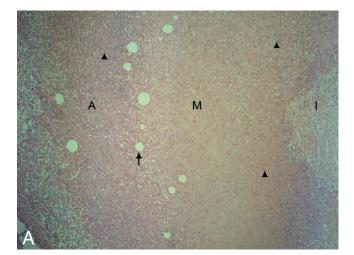

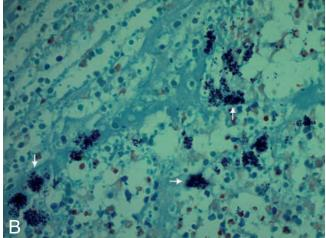

Fig. 3. — Correlation with the microscopic view. A. Axial section of the whole arterial wall (Hematoxylin eosin staining, magnification x 50). The intima (I) is thickened by necrosis. In the tunica media (M) the layer of circumferential smooth muscle cells is completely disorganized and is necrotic. The adventice (A), still recognizable by residual adipocytes (arrow), is also involved by necrosis. Both internal and external elastic lamina have disappeared. Results show the arterial wall to be widely thickened and the main component is necrosis and infiltration by bacteria and white blood cells (black arrowheads). The hypoattenuating ring around the aneurysm (mean density: 20 HU) is probably the thickened arterial wall by necrosis. B. A Gram staining illustrates cocci (magnification: x 400, white arrows). Blood cultures were twice positive for Staphylococcus Aureus.

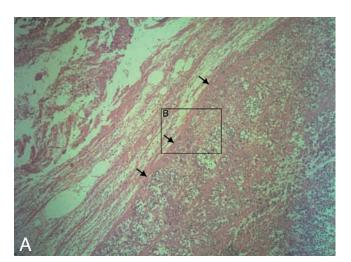

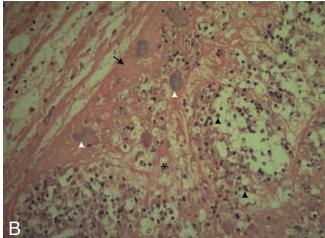

Fig. 4. — Views of the peripheral part of the arterial wall. Hematoxylin eosin staining, magnification x 100 (A) and x 200 (B). The outest part of the tunica adventitia displays fibrotic changes (black arrows), containing a necrotic area (\*) rich in inflammatory cells (black arrowheads) and bacteria (white arrowheads). It represents the outer limits of inflammatory changes, like the shell of an abscess.

ment of the aneurysm and actually represent the most common radiological finding. The shape of mycotic aneurysms is typically saccular, often with lobular contours. The wall of infected aneurysms does not contain atheromatous calcifications in more than 70% of cases, which is in sharp contrast with aneurysms associated with atheromatosis (2, 8). In case of preexisting aortic wall calcifications, a disruption of these calcifications may occur in close proximity to the infected aneurysm. The absence of any identifiable mural thrombus seems to be a reliable sign in favor of an infectious origin, probably due to the rapidity of the aneurysmal process. A less common occurrence is the presence of gas pockets located within the aortic wall or within the surrounding tissues. Although rarely found, this feature is very specific, appearing early before aneurysm formation (9). Vertebral body changes may also be seen but are uncommon. In our patient, many of these characteristics were present (Fig. 1, 2).

Microscopic examination of the resected artery demonstrated a marked destruction of the vascular wall, accompanied by numerous gram-positive cocci, a finding con-

sistent with the presence of Staphylococcus aureus in blood cultures. The tunica media was still present but barely recognizable, due to liquefactive necrosis. Likewise, the internal layer of the adventitia was involved by the necrotic process (Fig. 3).

Infected aneurysm is usually defined as a pseudo-aneurysm, because the artery dilatation does not comprise tree layers like arterial wall, but instead tunica adventitia and adjacent connective tissues. In our patient, the three layers of the vascular wall contained necrotic areas, which resulted in a larger

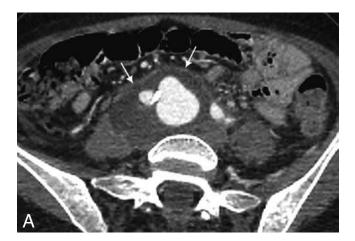

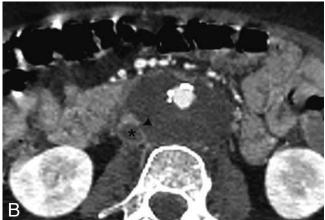

Fig. 5. — Comparison with abdominal CT examination after intravascular contrast injection at venous phase. A. Axial view. Ring enhancement at portal phase in the periphery of the hypoattenuating mantle, features which are typically found in cases of abscess (white arrows). B. Axial view a few centimeters higher. Repercussion on the adjacent structures. We see a complete thrombosis of the inferior vena cava (\*) that is in the infectious process, with the medial part of this wall disappearing (arrowhead). The vein was not found during open surgery.

thickness than normal. The hypoattenuating concentric peri-aortic rim described as "edema" may probably correspond to this thickened but necrotic vascular wall, a finding that may also explain a hypoattenuating aspect on CT-scan images.

Furthermore, we also noted a peripherical ring enhancement in the concentric rim of edema adjacent to the right primitive iliac artery, at the portal phase. This finding was previously considered as abscess formation in the retroperitoneum (7). In our patient, the outer part of tunica adventitia was walled off by a fibrous capsule that contained leukocytes mixed with necrotic debris and gram-positive cocci. This is believed to correspond to the peripherical ring enhancement which is more visible at the portal phase (Fig. 4, 5).

The development of infectious aneurysms is usually rapid, within a few weeks or less. As a result, these aneurysms are prone to precocious rupture, which is the initial clinical presentation in 20% of cases with clinically hypovolemic shock and heavy pain in the back area. The aneurysmal free rupture is associated with imaging features: retroperitoneal fat infiltration by hyperattenuating fluid (blood) and active intravascular contrast extravasation (10). Moreover, 47 to 75% of aneurysms are in impending or contained rupture (1, 5, 10), as usually described by the surgeon at the operation. This simply means that the wall of the infected aneurysm is widely necrotic but still contains the rupture. Contained rupture is a surgical and pathological diagnosis but

not an imaging one: indeed, imaging studies merely illustrate the free rupture of the aneurysm.

To our knowledge, additional investigations that should be performed in case of infected aneurysm are not well defined. However, the origin of bacteriema should be determined, as far as possible. In this regard, our patient was immunocompetent and did not take intravenous drug. Transesophageal echography, Tc99 white blood cell scan, and oral examination did not reveal any anomaly. Therefore, the origin of bacteriema in our patient still remains unknown. The usefulness of PET-CT in such situation needs to be defined.

Surgical repair is the definitive therapeutic procedure following antibiotic therapy. Perioperative antibiotics usually are administered during 6 weeks. There is no current consensus regarding the benefit of lifelong antibiotics.

The optimal surgical management remains controversial and under debate. Two types of repair are available, including in situ stent graft interposition after extensive debridement, or extraanatomic bypass. The theoretical advantage of extraanatomic bypass is a reconstruction remote from the infection. However, high incidences of complications have been reported in this technique. In situ grafting is therefore considered as a safe option in many patients (5)). Perioperative mortality varies according to series but reaches approximately 20%. In this regard, there is no significant difference between the two types of surgical repair (4). In many studies, in situ repair was preferred, whenever feasible (4, 5, 11, 12). Endovascular aneurysm repair (EVAR) may also represent a less invasive alternative, especially in patients with comorbidity (5).

Our patient was surgically treated with venous *in situ* homograft, after failure of an extraanatomic graft using a femoro-femoral (left to right) crossover bypass with Goretex.

# Conclusion

We reviewed several CT signs that characterize infected aneurysm: a saccular shape, the absence mural calcifications and thrombosis, disruption of calcification wall. We correlated the features observed with histologic findings that appear to be more specific in order to better define them. The peripheral ring enhancement visible at the portal phase corresponds to the fibrous capsule at the outer part of the adventice, the beginning of an abscess formation around the destroyed arterial wall.

These signs explain why it is termed a pseudo-aneurysm, as there remains no functional arterial wall, even if the three layers (intima, media, tunica adventitia) are still present. In fact, every mycotic aneurysm is in "impending rupture" even if no intravenous contrast extravasation is present.

Physicians should understand the seriousness of these features in order to make a correct diagnosis, especially in the early stages of this disease, to ensure prompt therapy.

## References

- Macedo T.A., Stanson A.W., Oderich G.S., Johnson C.M., Panneton J.M., Tie M.L.: Infected aortic aneurysms: imaging findings. Radiology, 2004, 231: 250-257.
- 2. Lee W-K., Mossop P.J., Little A.F., Fitt G.J., Vrazas J.I., Hoang J.K., Hennessy O.F.: Infected (mycotic) aneurysms: spectrum of imaging appearances and management. *Radiographics*, 2008, 28: 1853-1868.
- Woon C.Y.L, Sebastian M.G., Tay K-H., Tan S.-G.: Extra-anatomic revascularization and aortic exclusion for mycotic aneurysms of the infrarenal aorta and iliac arteries in an Asian population. Am J Surg, 2008, 195: 66-72.
- 4. Oderich G.S., Panneton J.M., Bower T.C., Cherry K.J., Rowland C.M., Noel A.A. et al.: Infected aortic aneurysms: aggressive presentation,

- complicated early outcome, but durable results. *J Vasc Surg*, 2001, 34: 900-908.
- Dubois M., Daenens K., Houthoofd S., Peetermans W.E., Fourneau I.: Treatment of mycotic aneurysms with involvement of the abdominal aorta: single-centre experience in 44 consecutives cases. Eur J Vas Endovasc Surg, 2010, 40: 450-456.
- Gonda R.L., Gutierrez J.O.H., Azodo M.V.U.: Mycotic aneurysms of the aorta: radiologic features. Radiology 1988, 168: 343-346.
- 7. Weintraub R.A., Abrams H.L.: Mycotic aneurysms, *AJR* 1968, 102: 354-362.
- Azizi L., Henon A., Belkacem A., Monnier-Cholley L., Tubiana J.-M., Arrive L.: Infected aortic aneurysms: CT features. Abdom Imag, 2004, 29: 716-720.
- Yang C.-Y., Liu K.-L., Lee C.-W., Tsang Y.-M., Chen S.-J.: Mycotic aortic aneurysm presenting initially as

- an aortic intramural air pocket. *AJR*, 2005, 185: 463-465.
- Rakita D., Newatia A., Hines J.J., Siegel D.N., Friedman B.: Spectrum of CT findings in rupture and impending rupture of abdominal aortic aneurysms. *Radiographics*, 2007, 27: 497-507.
- Brossier J., Lesprit P., Marzelle J., Allaire E., Becquemin J.-P., Desgranges P.: New bacteriological patterns in primary infected aorto-iliac aneurysms: a single-centre experience. Eur J Vasc Endovasc Surg, 2010, 40: 582-588.
- 12. Kyriakides C., Kan Y., Kerle M., Cheshire N.J., Mansfield A.O., Wolfe J.H.N.: 11-Year experience with anatomical and extra-anatomical repair of mycotic aortic aneurysms. *Eur J Vasc Endovasc Surg*, 2004, 27: 585-589.